ISSN: 0191-3123

ultrastructural pathology

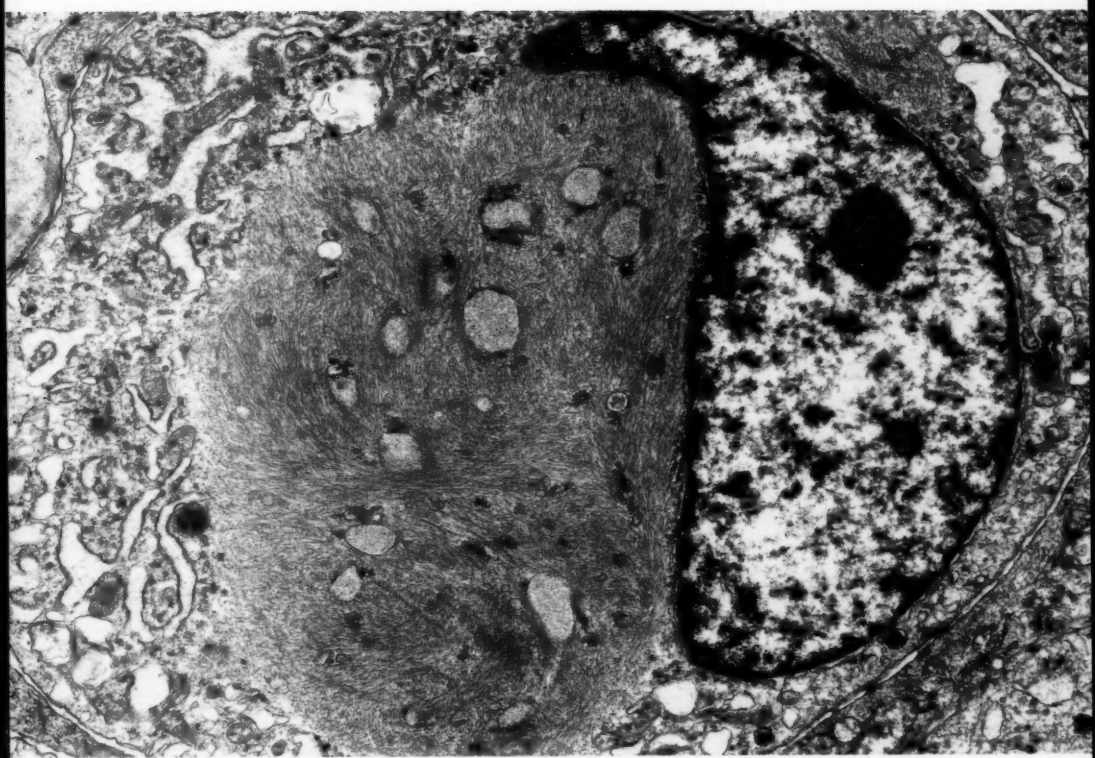

hemisphere

VOLUME 15 1991

ultrastructural pathology

EDITOR–IN–CHIEF

Jan Vincents Johannessen, MD, PhD
Director of The Norwegian Radium Hospital
and Institute for Cancer Research
Oslo 3, Norway
(2) 50 60 50 (office) (2) 53 02 93 (home)

EDITOR

Victor E. Gould, MD
Professor and Associate Chairman
Department of Pathology
Rush–Presbyterian–St. Luke's Medical Center
1753 West Congress Parkway, Chicago, IL 60612
(312) 942-2261

Editorial Board

H. Battifora Duarte
K. Bensch Stanford
F. Bosman Rotterdam
R. D. Brunning Minneapolis
P. H. Carstens Louisville
I. Damjanov Philadelphia
R. DeLellis Boston
R. Erlandson New York
A. Ferenczy Montreal
F. N. Ghadially Ottawa
S. Hammar Seattle
P. Heitz Zurich
D. Henderson Bedford Park
K. Henry London
G. A. Herrera Jackson
H. Ioachim New York
G. Klöppel Brussels
C. Kuhn Pawtucket
J. Lechago Dallas
B. Mackay Houston
G. Majno Worcester
G. Mierau Denver
J. M. Nesland Oslo
L. Ozzello New York
J. Rosai New York
R. Sibley Stanford
H. Sobel East Orange
M. Sobrinho-Simões Oporto
E. Solcia Pavia
B. Spargo Chicago
G. Steiner New York
P. Stoebner Grenoble
M. M. Schwarz Chicago
J. Terzakis New York
P. G. Toner Belfast
I. Virtanen Helsinki
E. Wills Sydney
E. Yunis Pittsburgh

Consulting Editors

H. Azar Tampa
T. Barka New York
E. Benditt Seattle
J. Churg New York
H. David Berlin
J. L. E. Ericsson Uppsala
W. W. Franke Heidelberg
D. L. Gardner Edinburgh
L. Grimelius Uppsala
D. W. King Chicago
V. T. Marchesi New Haven
M. Mukai Tokyo
R. Perez-Tamayo Mexico City
G. B. Pierce Denver
J. Polak London
D. Scarpelli Chicago
S. C. Sommers New York
R. D. Terry New York
B. M. Wagner Orangeburg
R. Weinstein Chicago
D. Zucker-Franklin New York

Abstracted and/or Indexed in: Excerpta Medica, Current Contents/Life Sciences, Science Citation Index, Chemical Abstracts Service, PATHDEX, Oncology Information Service, Index Medicus (USA), Referativnyi Zhurnal (USSR), and BIOSIS.

Editorial Office: Jan Vincents Johannessen, M.D., Ph.D., Director, Norwegian Radium Hospital and Norsk Hydro's Institute for Cancer Research, Oslo 3, Norway.

Publishing, Advertising, and Production Offices: Publishing and Advertising: Hemisphere Publishing Corporation, 79 Madison Avenue, Suite 1106, New York, NY 10016-7892, (212) 725-1999; or Taylor & Francis Ltd., Rankine Road, Basingstoke, Hampshire RG24 0PR, England. Production: Hemisphere Publishing Corporation, 1101 Vermont Avenue, N.W., Suite 200, Washington, DC 20005-3521, Telephone (202) 289-2174, Deena Williams Newman, Production Editor.

Ultrastructural Pathology (ISSN 0191-3123) is published bimonthly by Taylor & Francis Ltd., 4 John Street, London WC1N 2ET U.K. for Hemisphere Publishing Corporation. Annual 1991 institutional subscription UK £223, US $379. Personal subscription rate available to home address only and must be paid for by personal check or credit card US $142, UK £82.

Second-class postage is paid at Jamaica, New York 11431. **U.S. Postmaster:** Send address changes to Ultrastructural Pathology, Publications Expediting Inc., 200 Meacham Avenue, Elmont, NY 11003.

Dollar rates apply to subscribers in all countries except the UK and the Republic of Ireland, where the sterling price applies. All subscriptions are payable in advance and all rates include postage. Subscriptions are entered on an annual basis, i.e., January to December. Payment may be made by sterling check, dollar check, international money order, National Giro, or credit card (AMEX, VISA, Mastercard/Access).

Orders originating in the following territories should be sent directly to: **Australia**—R. Hill & Son, Ltd., Suite 2, 119 Gardenvale Road, Gardenvale, Victoria, Australia 3185. **India**—Universal Subscription Agency Pvt. Ltd., 101-102 Community Centre, Malviya Nagar Extn., Post Bag No. 8, Saket, New Delhi. **Japan**—Kinokuniya Company Ltd., Journal Department, P.O. Box 55, Chitose, Tokyo 156, Japan. **New Zealand**—R. Hill & Son, Ltd., Private Bag, Newmarket, Auckland 1. **USA, Canada, and Mexico**—Taylor & Francis, Inc./Hemisphere Publishing Corporation, 1900 Frost Road, Suite 101, Bristol, PA 19007, USA. **UK and all other territories**—Taylor & Francis, Ltd., Rankine Road, Basingstoke, Hampshire RG24 0PR, England.

Copyright © 1991 by Hemisphere Publishing Corporation. All rights reserved. Printed in the United States of America. Authorization to photocopy items for internal or personal use, or the internal or personal use of specific clients, is granted by Hemisphere Publishing Corporation for libraries and other users registered with the Copyright Clearance Center (CCC) Transactional Reporting Service, provided that the base fee of $3.00 per copy, plus .00 per page is paid directly to CCC, 27 Congress St., Salem, MA 01970, USA.

The publisher assumes no responsibility for any statements of fact or opinion expressed in the published papers or in the advertisements. **Ultrastructural Pathology** is owned by Hemisphere Publishing Corporation.

Contents of Volume 15

Number 1

iii **Editorial**

1 **Significance of Cytoplasmic Inclusions in Lupus Nephritis**
V. S. Venkataseshan, E. Marquet, and E. Grishman

15 **Electron Microscopic Definition of Intestinal Endocrine Cells: Immunogold Localization and Review** W. O. Dobbins, III, and L. L. Austin

41 **Ultrastructure of Well-Differentiated Adenocarcinoma of the Gallbladder**
Akitoshi Koga, Shinji Momii, Masato Eguchi, and Takao Makino

49 **Gastrointestinal Autonomic Nerve Tumor** Carla Beltran MacLeod and Maria Tsokos

57 **Crystalloid Structures in Retroperitoneal Paragangliomas: A Light and Electron Microscopic Study** K. Kyriacou, F. H. Shipkey, and R. Loewen

69 **Malignant Myoepithelioma of the Larynx with Massive Metastatic Spread to the Liver: An Ultrastructural and Immunocytochemical Study**
Roberto Ibrahim, Dennis J. Bird, and Marcel W. Seiler

77 **Microtubular Aggregates in the Rough Endoplasmic Reticulum of Sacrococcygeal Chordoma**
Yoshimichi Ueda, Isao Nakanishi, Hiroyuki Tsuchiya, and Katsuro Tomita

83 **Rapid Ultrasonic Bath Processing for Electron Microscopy** Ian A. Robb, Blair F. Carpenter, and Carmencita L. Jimenez

87 **Phenotypic Cytoskeletal Heterogeneity in Melanoma, a Challenge to the Surgical Pathologist Evaluating a Poorly Differentiated Neoplasm: An Illustrative Case** Bret C. Allen and Guillermo A. Herrera

99 ***Case for the Panel:*** **Unusual Intracytoplasmic Electron-Dense Material in Nasu-Hakola Disease**

Number 2

iii **Editorial**

105 **A Quantitative Comparison of Light and Electron Microscopic Diagnoses in Specimens Obtained by Fine-Needle Aspiration Biopsy** Irving Dardick, Hossein M. Yazdi, Carol Brosko, Peter Rippstein, and Nancy M. Hickey

131 **Immunohistochemical Features of Giant Cell Carcinoma of the Lung: Patterns of Expression of Cytokeratins, Vimentin, and the Mucinous Glycoprotein Recognized by Monoclonal Antibody A-80**
G. Chejfec, A. Candel, Desiree S. Jansson, William H. Warren, George K. Koukoulis, James E. Gould, George L. Manderino, Gary T. Gooch, and Victor E. Gould

139 **Intranuclear and Intranucleolar Tubular Inclusions in Gastric Adenocarcinoma Cells** Rosario A. Caruso

149 **Electron Microscopic Study of Adenoid Cystic Carcinoma** Jenö Ormos and Andrea Halász

159 **Ependymoma: Ultrastructural Studies of Two Cases** John G. Guccion and Nirmal Saini

167 **Idiopathic Calcinosis of the Scrotum: Scanning Electron Microscopic Study with X-Ray Microanalysis** Laszlo Füzesi, Günter Hollweg, Willy Lagrange, and Christian Mittermayer

175 **Apatite Determination and Distribution in an Early Stage of Gallbladder Calcification** A. L. Arsenault, G. P. Jevon, R. H. Riddell, and G. T. Simon

185 **Ultrastructural Observation of Calcification in a Pleomorphic Adenoma of the Parotid Gland** J. D. Harrison

189 ***Intriguing Case:*** **Tumorlets of the Lung—An Ultrastructural Study** Chikao Torikata

197 ***Case for the Panel:*** **Sacral Tumor with Neuroendocrine Differentiation**

Number 3

iii **Best Paper of the Year 1987**

203 **Prognostic Relevance of Silver-Stained Nucleolar Proteins in Sarcomatoid Carcinomas of the Breast** Vincenzo Eusebi, Maria G. Cattani, Janez Lamovec, Davide Treré, Claudio Ceccarelli, Paolo Veronesi, Claudio Clemente, and Massimo Derenzini

215 **Ultrastructural Localization of Synaptophysin to the Secretory Granules of Normal Glucagon and Insulin Cells in Human Islets of Langerhans** Moshe Kalina, Agneta Lukinius, Lars Grimelius, Anders Höög, and Sture Falkmer

221 **Giant Mitochondria and Intra-mitochondrial Inclusions in Benign Thyroid Lesions** Carlos Matias, J. F. Moura Nunes, Luis G. Sobrinho, and Jorge Soares

231 **Ultrastructural Study of Mitochondria in Oncocytes** Ryuji Kataoka, Yukikazu Hyo, Tsutomu Hoshiya, Hiroshi Miyahara, and Takashi Matsunaga

241 **Ultrastructural Morphology of Folliculo-Stellate Cells in Human Pituitary Adenomas** Andrea Sbarbati, Adnan Fakhreddine, Carlo Zancanaro, Lamberto Bontempini, and Saverio Cinti

249 **Confronting Cisternae and Ciliated Cells in Malignant Pleural Mesothelioma: An Ultrastructural Study** Chikao Torikata, Toshiaki Kawai, and Mitsuo Nakayama

257 **Malignant Enterochromaffinlike Cell Carcinoid of the Gastric Stump: An Ultrastructural Study** Tiziana D'Adda, Cinzia Azzoni, Angelo Franzé, and Cesare Bordi

267 **Intranuclear Helioid Inclusions in Mammary Intraductal Hyperplasias** F. A. Tavassoli, R. M. Majeste, and R. C. Snyder

281 **The c-*erbB*-2 Protein in Primary and Metastatic Breast Carcinomas** Jahn M. Nesland, Lars Ottestad, Anne-Lise Børresen, Kåre E. Tvedt, Ruth Holm, Reino Heikkilä, and Kjell Tveit

291 ***Intriguing Case:* Nondifferentiated-Type Small Cell Sarcoma of Kidney in a Young Woman** Gianluca Taccagni, Maria Rosa Terreni, Valentina Caputo, Biagio Eugenio Leone, and Angelo Cantaboni

301 ***Case for the Panel:* An Unusual Malignant Sarcoma of the Omentum with Extensive Intraperitoneal Metastases and Small Bowel Obstruction**

309 ***Case for the Panel:* Cytoplasmic Structures in the Cells of Esophageal Squamous Cell Carcinomas**

311 **Readers' Forum**

Numbers 4–5

v **Editorial**

Section 1: Controversial Spindle Cell Tumors

315 **Controversial Spindle Cell Tumors: An Overview** G. Richard Dickersin and Robert A. Erlandson

317 **Review and Update: Oncogenic Osteomalacia-Rickets** Noel Weidner

335 **The Enigmatic Perineurial Cell and Its Participation in Tumors and in Tumorlike Entities** Robert A. Erlandson

353 **Lipid-Rich Rhabdomyosarcoma—A Potential Source of Diagnostic Confusion** Craig W. Zuppan, Gary W. Mierau, and Douglas A. Weeks

361 **Sarcomatoid Renal Cell Carcinoma Metastatic to the Heart: Report of a Case** Dennis J. Bird, Joseph P. Semple, and Marcel W. Seiler

367 **A Study of Spindle Cell Sarcomas Showing Myofibroblastic Differentiation** B. P. Eyden, S. S. Banerjee, M. Harris, and A. Mene

379 **Synovial Sarcoma: A Review and Update, with Emphasis on the Ultrastructural Characterization of the Nonglandular Component** G. Richard Dickersin

403 **Primitive Pelvic Sarcoma Resembling Clear Cell Sarcoma of Kidney** Douglas A. Weeks, Richelle L. Malott, Craig Zuppan, Gary W. Mierau, and J. Bruce Beckwith

409 ***Intriguing Case:* Myoid Gonadal Stromal Tumor with Epithelial Differentiation (? Testicular Myoepithelioma)** Noel Weidner

Section 2: Mediastinal Lesions

419 **The Diagnosis of Thymoma: A Review** Elizabeth H. Hammond and Robert L. Flinner

439 **Lymphomas of the Mediastinum** Claire M. Payne, Thomas M. Grogan, and Catherine M. Spier

475 **Aorticopulmonary Paraganglioma (Aortic Body Tumor): Report of a Case** Dennis J. Bird and Marcel W. Seiler

481 ***Intriguing Case:*** **Atypical Tumor of the Mediastinum: Epithelioid Hemangioendothelioma Containing Metaplastic Bone and Osteoclastlike Giant Cells** Noel Weidner

489 ***Intriguing Case:*** **Solitary Fibrous Tumor of the Mediastinum** Noel Weidner

Section 3: Upper Abdominal Neoplasms

495 **Upper Abdominal Neoplasms: An Introduction and Selected References** Bruce Mackay

503 **Gastrointestinal Stromal Tumor of the Duodenum: A Case Report** Robert L. Flinner and Elizabeth H. Hammond

509 **Retroperitoneal Sarcoma with Features Suggestive of Alveolar Soft Part Sarcoma** Per H. B. Carstens

515 **Malignant Mesothelioma of Peritoneum** Noel Weidner

521 **Cytokeratin-Containing Globular Filamentous Bodies in Renal Oncocytoma** Stephen M. Bonsib and Carol Bray

531 **Angiomyolipoma of the Kidney with Lymph Node Involvement** S. Jaweed Ansari, Robert A. Stephenson, and Bruce Mackay

539 ***Intriguing Case:*** **Oncocytic Adrenal Cortical Adenoma** Robert A. Erlandson and Victor E. Reuter

549 **Oncocytic Adrenal Cortical Carcinoma** Adel K. El-Naggar, Douglas B. Evans, and Bruce Mackay

557 **Pheochromocytoma** Richard R. Gómez, Barbara M. Osborne, Nelson G. Ordóñez, and Bruce Mackay

563 **Hepatic Angiomyolipoma with Striated Granules and Positivity with Melanoma-Specific Antibody (HMB-45): A Report of Two Cases** Douglas A. Weeks, Richelle L. Malott, Mark Arnesen, Craig Zuppan, Delmar Aitken, and Gary Mierau

573 **Acinar Cell Carcinoma of the Pancreas** P. Anthony di Sant'Agnese

579 **Islet Cell Tumor** Brendan Fitzpatrick, Nelson G. Ordoñez, and Bruce Mackay

Number 6

iii **Editorial**

585 **Correlative Light and Scanning Electron Microscopy of Intestinal Giardiasis, Cryptosporidiosis, and Spirochetosis** Donna J. Lager and Steve K. Landas

593 **Ultrastructural Changes Associated with Peripheral Neuropathy in HIV/AIDS** Paulette Mezin, Jean-Paul Brion, Jacques Vermont, Max Micoud, and Pierre Stoebner

603 **Skeinoid Fibers: An Ultrastructural Marker of Neurogenic Spindle Cell Tumors** Kyung-Whan Min

613 **Myogenic Stromal Tumor of the Male Breast (So-Called Myofibroblastoma)** Louis R. Bégin

623 **Osteoclast Origin of Giant Cells in Giant Cell Tumors of Bone: Ultrastructural and Cytochemical Study of Six Cases** Yoshio Mii, Yoshizumi Miyauchi, Toru Morishita, Shuichi Miura, Kanya Honoki, Makoto Aoki, and Susumu Tamai

631 **Interdigitating Reticulum Cell Sarcoma with Unusual Features** Samuel P. Hammar, Robert H. Rudolph, Dawn E. Bockus, and Franque L. Remington

647 **Neuroblastic Differentiation of Metastases of Medulloblastoma to Extracranial Lymph Node: An Ultrastructural Study** J. Alwasiak, B. Mirecka, L. Wozniak, and P. P. Liberski

655 **Carcinoid Tumor of the Kidney with Morphologic and Immunohistochemical Profile of a Hindgut Endocrine Tumor: Report of a Case** Phyllis C. Huettner, Dennis J. Bird, Young C. Chang, and Marcel W. Seiler

663 ***Intriguing Case:* Filamentous Inclusions of Unusual Composition and Architecture in a Metastatic Tumor Showing Myoepithelial Differentiation** Brian Eyden, Irving Dardick, and Paul Bishop

671 ***Case for the Panel:* Thymic Tumors**

675 ***Case for the Panel:* Unusual Ultrastructural Features**

681 **Readers' Forum**

683 **Announcement**

Following page 684:

Title Page to Volume 15

Contents of Volume 15

Author Index to Volume 15

Subject Index to Volume 15